# **EFFECT OF KAOLIN ON HISTOPATHOLOGICAL ALTERATIONS IN CYPRINUS CARPIO CHALLENGED WITH PSEUDOMONAS AERUGINOSA** Noor M. Salman Lecturer

Coll. Vet. Med., University of Baghdad noor.mohammed1400@covm.uobaghdad.edu.iq

### ABSTRACT

This study aimed to assess the role of kaolin in reducing the adverse effect of Pseudomonas aeruginosain common carp, Cyprinus carpio. Specifically, the histopathological alterations in kidney, spleen and liver were investigated. Firstly, P. aeruginosa was isolated from infected fish. A total of 100 fish (40.8 ± 2 g)were divided into five groups in duplicate (10 fish in each replicate) as:control healthy (C-) group uninfected and without kaolin treatment; (C+): fish were infected with P. aeruginosa and without kaolin treatment. Group T1, T2 and T3 fish were infected experimentally with P. aeruginosa (LD<sub>50=</sub> 2±0.2×10<sup>9</sup> CFU ml<sup>-1</sup>), andtreated with kaolin at concentrations of 4, 6, 8 g/L for 7 successive days respectively. Kidney sections in positive control showed hydrobic degeneration, reduction of hemopotic tissue, and nuclear pyknosis. Spleen sectionsexhibited melanomacrophage aggregation and congestion in red bulb of the positive control. While, liver sections revealed necrosis of hepatic cells and cellular vacuolation. All of these alterations were lesser of extent in kidney, spleen and liver in kaolin treated groups. Overall, this study provides insights into the potential use of kaolin as a treatment for against *P. aeruginosa* in common carp and may contribute to the understanding of the mechanisms underlying histopathological alterations in response to bacterial infections. As well as, histopathological alterations provides detailed information and a powerful tool about the cellular and subcellular structure of tissues and organs.

Keywords: common carp- hemorrhagic septicemia-kidney-spleen

سلمان

مجلة العلوم الزراعية العراقية- 2025 :56 (3):1039-1035 تأثير العلاج بالكاولين على التغيرات النسجية المرضية في اسماك الكارب الشائع Cyprinus carpio المصابة تجريبيا ببكتريا Pesuydomonas aeruginosa

> نور محمد سلمان مدرس كلية الطب البيطري - جامعة بغداد

#### المستخلص

هدفت الدراسة تقييم دور الكاولين في تقليل التأثير لبكتريا Pseudomonasaeruginosa في اسماك الكارب الشائع Cyprinus carpio. تم فحص التغيرات النسجية المرضية في الكلي والكبد والطحال. أولاً ، تم عزل P. aeruginosa من الأسماك المصابة. تم تقسيم 100 سمكة إلى خمس معاملاتبمكرربن (10 سمكة في كل مكرر) على النحق التالي: معاملة السيطرةالسليمة (-C) غير المصابة وبدون علاجباالكاولين. (+C): أصيبت الأسماك ببكتيربا P. aeruginosa وبدون علاج الكاولين. أصيبت المعاملات T1 و T2 و T3 تجرببياً بالبكتيربا ( CFU × 10<sup>9</sup> CFU و LD<sub>50</sub> = 2 ± 0.2 × 10<sup>9</sup> CFU ml<sup>-1</sup>) وعولجت بالكاولين بتراكيز 4 و6 و 8 غم/ لتر لمدة 7 أيام متتالية. أظهرت المقاطع النسجيةللكلى في +C تنكسًا مائيًا ، وتقلصًا في الأنسجة الدموبة ، وتغلظ في الانوبة. أظهر نسيج الطحال تراكم الميلانوما واحتقان في اللبالاحمرامعاملة+C. ، بينما أظهرت مقاطع الكبد تنخر الخلايا الكبدية والفجوات الخلوية.كانت كل هذه التغييرات أقل تاثيرا في الكلى والكبد والطحال في المعاملات المعالجة بالكاولين. بشكل عام ، تشير هذه الدراسة حولامكانيةاستخدام الكاولين كعلاج بكتيري في اسماك الكارب الشائع وقد تساهم في فهم الآليات الكامنة وراء التغيرات النسجية المرضية استجابة للعدوى البكتيرية. علاوة على ذلك، توفر التغيرات النسجية المرضية معلومات مفصلة وأداة قوية حول البنية الخلوية وشبه الخلوية للأنسجة والأعضاء.

الكلمات المفتاحية: الكارب الشائع، الانتان الدموي، الكلية، الطحال

This work is licensed under a Creative Commons Attribution 4.0 International License. Copyright@ 2025 College of Agricultural Engineering Sciences - University of Baghdad.

Received:15 /4/2024, Accepted:14/8/2024, Published:30 June.

 $(\mathbf{\hat{u}})$ 

CC

# **INTRODUCTION**

Pseudomonads as one of the most serious pathogens responsible for significant economic losses. Particularly, Pseudomonas aeruginosa is highlighted as a causative agent of "nosocomial infections. hemorrhagic septicemia, and ulcerative syndrome in numerous fish species, resulting in high mortality rates and significant negative global fish production impacts on the industry". Pseudomonas can also be problematic for human consumers (20).Additionally, Pseudomonas have been identified in seafood spoilage and ready-to-eat foodstuffs, which can pose a risk to human health if consumed. The use of antibiotics to control fish pathogens has become a contentious issue in recent years, as there is increasing concern over the potential for crossresistance to antimicrobial agents that are also used in human medicine. This means that the use of antibiotics in aquaculture could contribute to the development of antibioticresistant bacteria that could potentially increasetoxicity, residues causing public health and environmental problems (15) lately, new clay such as kaolin has been reported to have various beneficial effects on the growth and health of fish and shellfish (3, 6,18, 19). Several studies have demonstrated that the inclusion of kaolin in fish and shellfish diets can enhance growth performance, improve feed conversion efficiency, and boost immune function. Additionally, kaolin has been shown to have a protective effect against various pathogens, such as bacteria and viruses, by increasing the animal's natural defenses (2, 8, 9, 25). Kaolin, a natural clay substance with many applications in the treatment of bacterial diseases. Kaolin is a hydrated aluminum silicate clay material synthesized from the mineral kaolinite, which is found in the crust of the earth (15, 16). Primary kaolinite produced through deposits are lowtemperature hydrothermal alteration of aluminum-rich silicates found in rocks such as granites. and quartz rhvolites. diorites. Secondary kaolinite deposits are found in nonmarine habitats where its parent minerals have transported under been non-alkaline circumstances (3, 21). There is no evidence of side effects on the host health; neither there

has been any adverse effect in hematological and biochemical parameters. It has a protective effect against entero-toxigenic strains like *Escherichia coli* (23). Based on above information, therefore the aim of this study to assess the role of kaolin on histopathological alterations in common carp, *Cyprinus carpio* experimentally infected with *P. aeruginosa*.

# MATERIALS AND METHODS

Pathogen Isolation and identification Pseudomonas aeruginosawas isolated from the kidney and liver of an infected carp fish displaying several clinical signs. Bacterial isolation was done according to method of Suhail (7). The bacteria were grown and subcultured on tryptic soy agar plates, refined, and re-suspended in either 0.85% NaCl or PBS. The concentration of the bacterial cell suspension was determined using "a Neubauerhaemocytometer", which yielded a concentration of  $0.2 \times 10^9$  CFU ml<sup>-1</sup>. Various biochemical characterize tests to this bacterium were performed using biochemical characterization of the bacterial cells using microbial biochemical identification tubes according to the manufacturer's instructions. In addition to, "Analytical Profile Index (API) test kits 20E and 20NE (Biomerieux)" were used to identify the bacterial species.

**Kaolin material:** The kaolin used in this work attained from the "State Company Form Ministry of Industry and Minerals" in Iraq in the form of a 10 Kg as a white powder package. This type of kaolin is likely a highquality, pure form of the mineral, which makes it suitable for various industrial and scientific applications.

**Experimental set up:** A total of 100 healthy common carp weighing approximately  $40.8 \pm 2$  g and length  $18\pm1.8$  cm were purchased from a local fish farm (Babylon/Iraq). Upon arrival, the fish were examined to ensure their health status. Following the health check, the fish were dip-treated with a 2% NaCl solution, which is a common disinfectant used in aquaculture to reduce the risk of bacterial and fungal infections. After the dip treatment, the fish were acclimated for 12 days in 80 L aerated fiber tanks before the start of the experiment. During the acclimation period, the fish were monitored closely for any signs of stress or illness and were fed a suitable diet to

ensure optimal health and growth. Following the acclmation period, the fish were divided into five groups of 10 fish in each replicate (5 groups  $\times 10$  fish  $\times 2$  replicates= 100 fish) as: control healthy (C-) group uninfected and without kaolin treatment ; (C+): fish were infected with P. aeruginosa and without kaolin treatment. Group 1 (T1), 2 (T2) and 3 (T3) fish were infected experimentally intraperitoneally with P. aeruginosa (LD<sub>50=</sub>  $2\pm0.2\times10^9$  CFU ml<sup>-</sup> <sup>1</sup>), andtreated with kaolin at concentrations of 4, 6, 8 g/L for 7 successive days respectively. These rates of kaolin were selected based on study of Al-Rudainy et al. (3). During the experiment, the fish were fed a standard commercial diet daily, at a rate of 2% of their body mass. This ensured that the fish received adequate nutrition to support their health. The tanks were cleaned daily to maintain water quality. Partial water exchanges were also performed regularly to further improve water quality. The physical and chemical parameters of the water were monitored daily to ensure that they remained within suitable ranges for the fish. Dissolved oxygen levels were measured at 6.8±1.30 mg/L, the temperature was maintained at 23.02±1.40 °C, and the pH was kept at 7.6±0.3. At the end of the experiment Fish were dissected for histopathological study.

Histopathological examination: For histopathology, the procedure was done based on the protocols developed by Mustafa and Ashor (6). The samples were first dissected and then placed in a neutral buffered formaldehyde solution (10%) to preserve their internal structure. The samples were then subjected to a series of treatments including rinsing, dehydration (using graded ethanol concentrations), embedding in paraffin wax with a melting point of 54-56°C, and sectioning using a rotary microtome. The resulting sections (5-8 µm thickness) were stained with "hematoxylin and eosin (H&E) for histopathological examination under a light microscope". This method allows for detailed analysis of the internal structure of the fish organs, providing insights into their anatomy and pathology.

# **RESULTS AND DISCUSSION**

Kidney sections of *C. carpio* of control group displayed normal structure of the renal tubules

and hemopoietic tissue. Positive control demonstrated reduction of hemopotic tissue, detached of epithelial cells from basal lamina with hydrobic degeneration and nuclear piknosis of renal tubules. While, T1 showed hydrobic degeneration with mild melanomacrophage aggregation. Wearers, T2 showed melanomacrophage and T3 aggregation (Figure1 A-F).Spleen sections revealed normal structure in C- while the C+ showed congestion with melanomacrophage aggregation. Kaolin treated groups showed melanomacrophage aggregation (Figure 2 A-D).Liver sections revealed normal appearance of the control group. Positive control exhibited necrosis of hepatic cells, nuclear piknosis and dilation of sinusoids. All of these changes were minor in extent in Kaolin treated groups (Figure 3 A-F). One of the key benefits of histopathology is its ability to provide detailed information about the cellular and subcellular tissues This structure of and organs. information can be used to diagnose diseases and to monitor the progression of disease over time. It can also be used to study the effects of drugs or other treatments on tissues and organs (6, 14). Another benefit of histopathology is that it can be used to investigate the underlying causes of disease, such as genetic mutations or environmental factors (17, 18). This information can help develop to new treatments and preventive measures to reduce the incidence and impact of diseases. In the present study, kaolin treatment markedly reduced the lesions in tissues of common carp. kaolin has several benefits in comparison to the use of antibiotics or other chemical agents. One of the most significant advantages is that kaolin does not contribute to the development of antibiotic resistance in bacteria, which is a growing concern in healthcare and agriculture. Antibiotic resistance occurs when bacteria develop the ability to survive exposure to antibiotics, making it more difficult to treat infections.Additionally, the use of kaolin does not introduce harmful chemical residues into the environment or consumer products, which can have negative impacts on human and environmental health (23). One of the mainhistopathological changes in the current study involvedmelanomacrophage aggregation specially in the spleen. The reason of the hemosiderosis was reported to be associated with  $\beta$ -hemolysin that result hemolysis inside the fish body followed by deposition of hemosiderin (13). Liver tissue showed necrotic hepatocyte in C+ group. These changes of tissue destruction was documented in the walking catfish, *Claris batrachus*by Angka(4), Nile tilapia, Oreochromisniloticus(1), infected experimentally with Aeromonas hydrophila. The reason of the necrosis of liver and kidney was described to be associated with the release of toxins and extracellular products such as hemolysin, protease, elastase by Pseudomonas produced aeruginosa(5), which could result to rapid death in severe cases (5).It is possible that the histopathological alteration observed in the spleen are could be due to the spleen being the primary initial target organ for the invading pathogen or due to the important role that the spleen plays in monitoring the blood stream against invading pathogens. The spleen is also a vital immune organ that plays a crucial role in filtering the blood and responding to foreign

antigens. In some infections, the spleen can become enlarged and dysfunctional, leading to a range of pathological changes (22, 24). The specific reasons for the histopathological changes observed in the spleen would depend on the nature of the pathogen and the specific immune response elicited by the host. pathogens Different can elicit different responses and cause different immune pathological changes in the spleen. Therefore, it is essential to identify the specific pathogen responsible for the infection and characterize the immune response elicited by the host to understand the histopathological changes observed in the spleen (10, 11, 12, 19). "In some infections, such as malaria, the spleen can become enlarged and dysfunctional, which can lead to a range of pathological changes. However, the specific reasons for the histopathological changes observed in the spleen would depend on the nature of the pathogen and the specific immune response elicited by the host" (20).

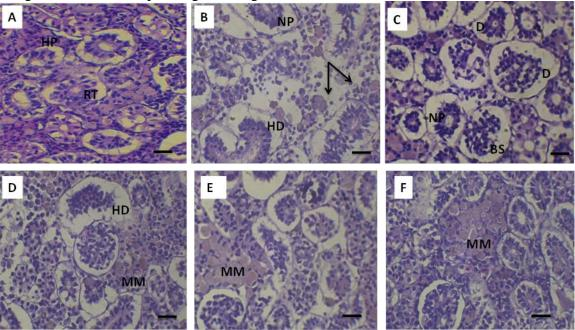

Figure 1. Photomicrographs of the kidney tissue of *C. carpio* treated with different concentrations of kaolin and experimentally infected with *Pseudomonas aeruginosa*A: control showing normal structure of the renal tubules (RT) of kidney and hemopoietic tissue (HP) B &C: positive control (C+) demonstrating reduction of hemopotic tissue (arrow), detached of epithelial cells from basal lamina (D) with hydrobic degeneration (HD) and nuclear piknosis

(NP) of renal tubules D: T1 showing hydrobic degeneration (HD) with mild melanomacrophage aggregation (MM). E&F : T2 & T3 showing hemosiderosis together with melanomacrophage aggregation (MM). H & E stain. Thickness = 5 mm. Scalebars= 50 mm

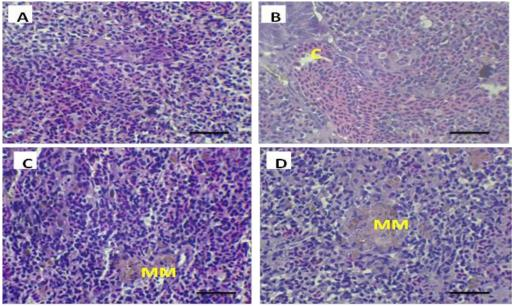

Figure 2. Photomicrographs of the spleen tissue of *C. carpio* treated with different concentrations of kaolin and experimentally infected with *Pseudomonas aeruginosa*A: control showing normal structure) B &C: positive control (C+) demonstrating congestion(C) and melanomacrophage aggregation (MM); D: represented T1, T2 and T3 showing melanomacrophage aggregation (MM). Thickness = 5 mm. Scalebars= 50 mm

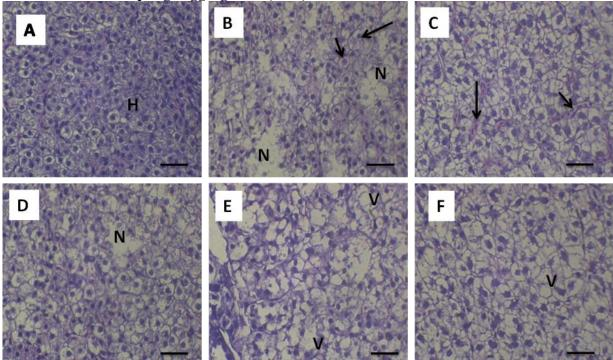

Figure 3.Photomicrographs of the hepatic tissue of *C. carpio* treated with different concentrations of kaolin and experimentally infected with *Pseudomonas aeruginosa*A: control showing normal structure of the hepatic tissue (H) of liver B &C: positive control (C+) demonstrating necrosis of hepatic cells (N), nuclear piknosis (black arrow) and dilation of sinusoids (arrows) D: T1 showing some areas of necrosis (N). E&F : T2 & T3 showing cellular vacuolation (V). H & E stain. Thickness = 4 mm. Scalebars= 50 mm.

### CONCLUSIONS

Overall, this study provides insights into the potential use of kaolin as a treatment for against *P. aeruginosa* in common carp and may contribute to the understanding of the

mechanisms underlying histopathological alterations in response to bacterial infections. As well as, histopathological alterations provides detailed information and a powerful tool about the cellular and subcellular structure of tissues and organs. This information can be used to diagnose diseases and to monitor the progression of disease over time. It can also be used to study the effects of drugs or other treatments on organs and tissues.

## **CONFLICT OF INTEREST**

The authors declare that they have no conflicts of interest.

## **DECLARATION OF FUND**

The authors declare that they have not received a fund.

## REFERENCES

1.Afifi, S. H., S. Al-Thobiatiand and M.S. Hazaa. 2000. Bacteriological and histopathological studies on *Aeromonas hydrophila* infection of Nile tilapia (*Oreochromisniloticus*) from fish farms in Saudi Arabia. Assiut Vet. Med. J. 42: 195– 205.

2. Anita M. Kelly, N. Renukdas, L. M. Barnett, B. H. Beck, H. A. Abdelrahman, and L. A. Roy, 2023. The use of kaolin as a prophylactic treatment to prevent columnaris disease (Flavobacterium covae) in commercial baitfish and sportfish species. Veterinary Sciences, 10(7), 441.

https://doi.org/10.3390/vetsci10070441

3.Al-Rudainy, A.J., S.A. Mustafa, A.A. Ashor and M.T. Bader. 2023. The role of kaolin clay on hematological, biochemical and survival rate of *Cyprinus carpio* challenged with *Pseudomonas aeruginosa*. Iraqi Journal of Agricultural Sciences 54(2): 472-477. https://doi.org/10.36103/ijas.v54i2.1723

4.Angka, S. 1990. The pathology of the walking catfish, *Clariasbatrachus* (L.), infected intraperitoneally with *Aeromonas hydrophila*. Asian Fish. Sci. 3: 343–351.

5-Asao, T., Y. Kinoshita, S. Kozaki, T. Uemuraand and G. Sakaguchi. 1984. Purification and some properties of *Aeromonas hydrophila* hemolysin. Infect. Immun. 46: 122–127.

6. Ashour, A. A., N. M. Salman, S. A. Mustafa and R. O. Nemah. 2019. Evaluation of hydrogen peroxide on controlling saprolegniasis in common carp, *Cyprinus carpio* L. .Biochem. Cell. Arch. 19(2): 4247-4252.

7.Ardura, A., A. R. Linde and E. Garcia-Vazquez. 2013. Genetic detection of *Pseudomonas spp.* in commercial amazonian fish. Int. J. Environ. Res. Public Health.10: 3954–3966.

8.Danabas, D. and T. Altun. 2011 Effects of zeolite (Clinoptilolite) on some water and growth parameters of rainbow trout (*Oncorhynchus mykiss*Walbaum, 1792), Dig. J. Nanomater. Biostruct, 6: 1111–1116.

9. Jawahar, S. A. Nafar, K. Vasanth, M.S. Musthafa, J. Arockiaraj, C. Balasundaram and R. Harikrishnan. 2016. Dietary supplementation of Zeolite growth on performance, immunological role, and disease in *Channastriatus* against resistance Aphanomycesinvadans. Fish Shellfish Immunol. 51: 161–169.

10. Lallier, R., F. Bernardand G. Lalonde.. 1984. Difference in the extracellular products of two strains of *Aeromonas hydrophila* virulent and weakly virulent for fish. Canad. J. Micro. 30: 900–904.

11. Liu, M.Z. X.J. Leng, X.Q. Li, C.W. Xiao and D.R. Chen. 2011. Effects of azomite on growth performance, intestinal digestive enzyme activities and serum nonspecific immune of grass carp (*Ctenopharyngodonidellus*). J. Zhejiang Univ. 37: 312–318.

12. Liu, A.J. X.J. Leng, X.Q. Li, L.P. Wang, Y.X. Luo and R.J. Zhu. 2009. Effects of Azomite on growth, intestinal structure and non-specific immunity of tilapia (*Oreochromisniloticus* x *O. aureus*). China J. Anim. Nutri. 21: 1006–1011.

13. Miyazaki, T. and N. Kaige. 1985. A histopathological study on motile aeromonad disease of Crucian carp. Fish Pathol. 21: 181–185.

14. Mustafa, S.A. and A.A. Ashor. 2021. Effect of chronic exposure to silver nanoparticles on histopathological manifestations of common carp, *Cyprinus carpio* L. .Biochem. Cell. Arch. 21(1): 2719-2725.

15. Mohamed, S, R., E. Y. Mohammady, M. M. Ali, M. A. Elashry, and M.S. Hassaan.. 2021. Potential effects of dietary ZnO supported on kaolinite (ZnO-K) to improve biological parameters, reproduction indices, lipid profile and antioxidant enzymes activities for broodstock of Nile tilapia (Oreochromis niloticus). Animal Feed Science and Technology, 281, 115117. https://doi.org/10.1016/j.anifeedsci.2021.1151 17

16. Minoru, K., and T Sakata. 1997. Fermentation of dietary carbohydrates to short-chain fatty acids by gut microbes and its influence on intestinal morphology of a detritivorous teleost tilapia (Oreochromis niloticus). Comparative Biochemistry and Physiology Part A: Physiology, 118(4), 1201-1207.

https://doi.org/10.1016/S0300-9629(97)00052-2

17-Mustafa, S. A., S.J. Davies and A.N. Jha. 2012. Determination of hypoxia and dietary copper mediated sub-lethal toxicity in carp, *Cyprinus carpio*, at different levels of biological organisation. Chemosphere. 87(4): 413–422.

18. Mustafa, S. A.and A.N. Jha.2022. Impact of Hypoxia and Dead Zones on Habitat Destruction and Fish Population: In: K.K. Jha and M. Campbell (Eds) Dynamics and Interrelations BetweenNature, Science, and Society, New York, pp: 158-160.

19. Musthafa, M.S. A.R.J. Ali, A.R.H. Ali, M.J. Mohamed, M. War, M.S. Naveed, M.K. Al-Sadoon, B.A. Paray, K. Umaa Rani, J. Arockiaraj, C. Balasundaram and R. Harikrishnan. 2016. Effect of Shilajit enriched diet on immunity, antioxidants, and disease resistance in *Macrobrachiumrosenbergii* (de Man) against *Aeromonas hydrophila*. Fish Shellfish Immunol. 57: 293–300.

20. Roberts, R. J. 2012. Fish Pathology. Wiley, Hoboken. p:77-82.

21. Sundaram Jawahar, Harikrishnan, Ramasamy, Chandran Srikanthan, Bilal Ahmad Paray, Mohammad K. Al-Sadoon, and Chellam Balasundaram. 2018. Kaolin incorporated diet on growth and immune response in Ctenopharyngodon idellus against Aeromonas hydrophila.Fish & Shellfish Immunology 77: 364-373.

https://doi.org/10.1016/j.fsi.2018.04.015

22. Tan, C.G. X.Q. Li, X.J. Leng, X.G. Su, L. Chen, B. Liu, F. Ma, X.Q. Cai and T. Guo. 2014. Effects of supplemental Azomite in diets on growth, immune function and disease resistance of white shrimp (*Litopenaeusvannamei*). Aquacult.Nutr. 20: 324–331.

23. Trckova, M. H. Vondruskova, Z. Zraly, P. Alexa, J. Hamrik, V. Kummer, J. Maskova, V. Mrlik, K. Krizova, I. Slana, L. Leva and I. Pavlik. 2009. The effect of kaolin feeding on efficiency, health status and course of diarrhoeal infections caused by enterotoxigenic*Escherichia coli* strains in weaned piglets, Vet. Med. 54: 47–63

24. Van Doan, H. S.H. Hoseinifar, M.A.O. Dawood, C. Chitmanat and K. Tayyamath. 2017. Effects of *Cordycepsmilitaris* spent mushroom substrate and *Lactobacillus plantarum* on mucosal, serum immunology and growth performance of Nile tilapia (*Oreochromisniloticus*), Fish Shellfish Immunol. 70: 87–94.

25. Ventura, M., and J. Grizzle, 1988. Lesions associated with natural and experimental infections of *Aeromonas hydrophila* in channel catfish, *Ictalurus punctatus* (Rafinesque). J. Fish Dis. 11: 397–407.