HISTOPATHOMICROBIAL EXAMINATION OF ECHINOCOCCOSIS IN LUNG AND LIVER INFECTED WITH KLEBSIELA PNEUMONIA

IN SHEEP OF IRAQ.

M. S. Hashim Assist Prof.

Dep. of Pathology, Coll.Vet. Med. University of Baghdad sachitmuna@yahoo.com.

ABSTRACT

Investigation about hydatid cyst infection in lungs and liver of sheep and its association with *Klebsiella pneumonia* was done ,specimens were collected from sick and healthy sheep at different slaughter houses in Iraq Cities, each specimens which contained cystic lesions were divided to three parts , 1st part was sent to microbial laboratory ,2nd part was sent to parasitology laboratory ,3rd part was sent to histopathology laboratory . A number (100) of infected specimens lung and liver were examined grossly in order to look for any cystic lesions, as well as each specimen was examined microbiologically, and were positive for both *Klebsiella pneumonia* and parasitism. Histopathological examination grossly showed cystic lesions on surfaces of lungs and livers with paleness appearance, microscopically pathological lesion mainly were edematous and hemorrhagic changes inside and outside alveoli in lung, with sever destructive and necrotic with hemolytic changes in livers .Reported results' concluded that most cystic lesions' specimens were presented in lung , liver which were infected with bacteria *Klebsiella pneumonia*.

Key word: respiratory, digestive, parasitic, bacterial, animals

مجلة العلوم الزراعية العراقية -2021 :52 (1):129-135

تشخيص نسيجي مرضي مايكروبي لداء المشوكات في رئة وكبد الاغنام المصابة بالكليبسيلا الرئوية في العراق مني ساجت هاشم

استاذ مساعد

فرع الإمراض - كلية الطب البيطري - جامعة بغداد

المستخلص

تم التقصي عن الاصابة بالاكياس المائية في رئات واكباد الاغنام وعلاقتها بالكليبسيلا الرئوية, العينات جمعت من حيوانات مريضة وصحيحة في مجازرمختلفة لمدن العراق, كل عينة كانت تحتوي آفات تكيسية قسمت الى ثلاث اجزاء, الجزأ الاول السل الى مختبرالهستوياثولوجي. البرأ الثاني ارسل الى مختبرالهستوياثولوجي. عدد100من عينات الرئات والاكباد شخصت عيانيا, وكذلك تم تشخيص العينات في المختبر. أظهرت النتائج انه اكثر من عدد100من العينات الكبدية ووالرئوية كانت مصابة بالاكياس المائية وكانت موجبة للاصابة بالكليبسيلا الرئوية.التشخيص المرضي أظهرآفات تكيسية على سطح الرئة والكبد مع مظهرشاحب. الآفات المرضية المجهرية بصورة رئيسية كانت تغيرات وذمية ونزفية داخل وخارج الحويصلات الرئوية, مع تغيرات تحطمية وتنخرية قاسية وتحلل دموي في الاكباد. استنتاج النتائج المسجلة الاصابة الطفيلية بالاكياس المائية كانت واضحة الوجود في الرئات والاكباد المصابة بالكليبسيلا الرئوية.

الكلمات المفتاحية: تنفسى،هضمى، طفيلى، بكتيري، حيوانات.

Received:10/11/2019, Accepted:13/2/2020

INTRODUCTION

The first discovery of infection with Klebsiella pneumonia was in Taiwan at 1980 in liver abscess biopsies of diabetic person in spite of their no biliary tract disorders. (9; 35). As sequel community's infection develops in other part of word and reach to Asia, North America, Europe and Australasia (10; 31). Virulence strains of klebsiella pneumonia have serotype K1 or K2 which are hyper mucoid strains (28).infection's spreads and results endophthalmitis's and meningitis's inflammations (29).Main routs hematological via portal vein (18). Other rout for infection through biliary rout. (21; 16; 22). Which associated with malignancy and bacteria's proliferation's within bile ducts in cases of ascending's cholangitis' invasive liver's lobs. (3; 24). Experimental researching on mouse's tissues found that K. pneumoniae passing intestine's barrier to producing liver's abscess's (8). Echinococcosis's term refer to parasiting disease's causing by Echinococcus sp.(7:11). Which related to family's Taeniidae , tapeworm's diseases the proper and zoon tic's host is Dog, others intermediate host Hyenas and Cats carry's the adults parasitic cyst's as sub clinic infection's factors asymptomatically, vitals' organs lung and liver are the target sites' for invasion maturation of larvae and growing mainly in body of infected individuals maturity phase contained internal or germinal's layer, then middle or lamina's layer and last's 3rd one adventitia's layer.(11; 14) About two or three million cases with E. granulosus reported of world life.(14; 15) Mostly in human's and animal's. Tearing effects led to irreversible punctuating cysts can released larval seeding within different organ's producing anaphylactic shock .(15).Slaughtering animals debris contained many cysts but they not mature enough to cause systemic distress, when these cysts feed's by dog's, they become mature and discrete within fecal materials and contaminated grass and plants and be effective for causing disease. (15;

34)Straining of Echinococcosis's from g1 to g10, g1 is sheep strain, g2 Tasmanian's sheep strain's, g3 is buffalo's ,all them beyond to Echinococcus granulosus, g4 strain special of equine which are intermediates host these strain is un mature and known Echinococcus equine's ,g5 is bovine strain's known Echinococcus ortleppi, g6 is camel's strains, g7 pig's strain's . g8, g9 and g10 named E. Canadensis's had been reported human(6;27)

MATERIALS AND METHODS

Survey samples

A – Infected lung's and liver's samples (100) were collected randomly from sheep in Iraqi Cities slaughter's housing.

B- Special cleaned containers; test's tubes and without fixatives' and another's with fixatives.

Experiment's sampling

- 1- lungs and livers piece's about 1cm³ size taken from enclosed lesions tissues t and fixed with 10% neutral formalin solution for, after few days all pieces were processing according to(19)(30).
- 2- Cystic lesions fluids were taken in special test tubes and centrifuged, supernatant's drop were examined on ordinary glass slide to see protoscolex under microscope (23)

Microbial test's API-20E

Biochemical examining collecting system constituting number of twenty biochemical tests which they are specificity to K. *pneumonia*. (12).

Examinations tests' hydatid cyst

Cystic fluids must be examining as following:

- 1-Put in tests tubes (6 ml).
- 2-Must is separated by centrifugation
- 3- Fluid droplet put on glass slides for showing protoscolex under light microscope. (25).

RESULTS AND DISCUSSION

Examined samples shows presence of cystic lesion in livers and lungs, indicated for existence of parasitism infection with hydatid cysts as well as the same samples were positive for bacterial infection with *K. pneumonia*. As shows in Table 1 and Figure 1.

Table 1. Infection rate of sheep lungs at slaughter house

Samples	Total	%
Lungs	100	52(52%)*
Livers	100	42(42%)*
None infected	6	(6%)

Survey showing highly incidences and significantly at *: P 0. 50

Microbiological results of abarotory analysis for examination of *Klebsiella pneumonia* were specific positive results as shows in Figure 1.

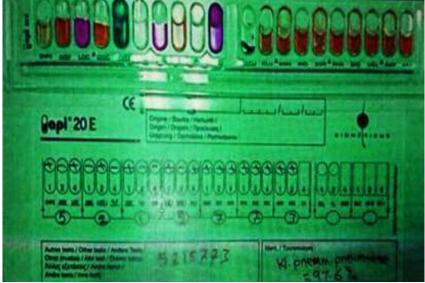

Figure 1. Results of the specific analysis of differentiated positive testes for diagnosis of *Klebsiella pneumonia* isolated from lungs and livers

Gross appearance: grossly appearance shows cystic structures scattered out of liver's and lungs' surfaces. Infected lungs and livers appears paleness with cystic lesions scattered within external or internal surface. Figure 2 A&B and C.

Microscopic appearance

On microscopically appearance hydatid cysts appeared have thick wall consists of three structural details: cellular laminated membrane; germinal membrane and protoscolex. Figure 3(A, B, C).

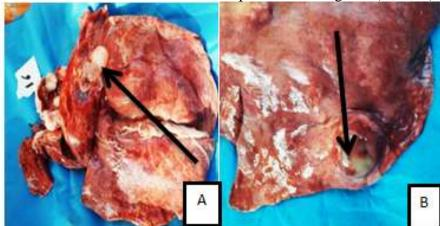

Figure 2. A&B liver. Gross appearance of hydatid cysts in examined samples. (arrow)

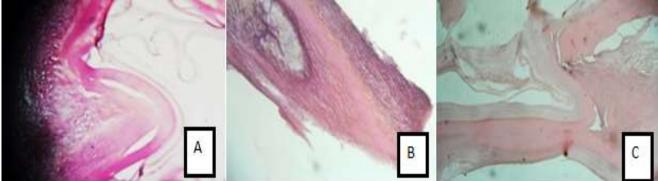

Figure 3. A, B and C: Examined Hydatid cysts showed their structure: A: protoscolex B: cellular laminated membrane C: germinal membrane and protoscolex

Affected lungs and livers , shows sever pathological changes closed to cystic lesion characterized by acute phase represented by heavy inflammatory response mainly neutrophils and eosinophil's with fluid oozing appear as edematous lesion , lung's alveoli

appears emphysematous and others sections of affected lungs have thick inter alveolar septa which refers to interstitials pneumonia occurrence. Figures 4.

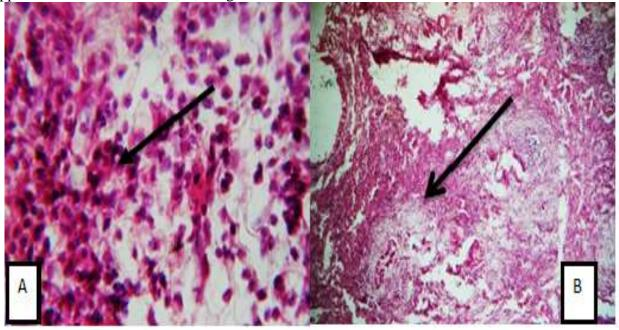

Figure 4 A.Lung of sheep infected with hydatid cysts and Klebsiella *pneumonia* shows eosinophil's inflammatory reaction due to aggregations of eosinophil's (black arrow); B: neutrophils infiltration with necrotic debris;

Other sections of examined lungs tissues and livers shows chronic inflammatory response represented by interstitial Pneumonias that's refers to inflammation of inter alveolar area within lungs parenchyma, in liver histopathogical examination observations mainly granulomatous and fibrotic changes

which resulting from chronic parasitic infection and harmful effects of worm' migration through blood vessels until reach to hepatic tissues accompanied by inflammatory reaction against parasitic and bacterial infection, as shows in Figure 5.

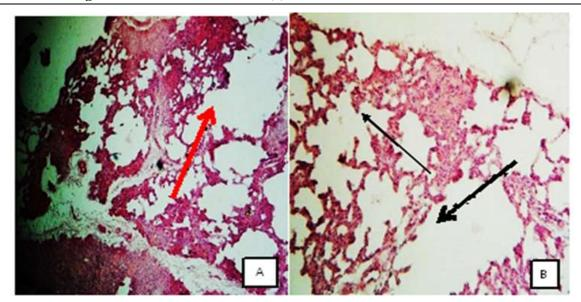

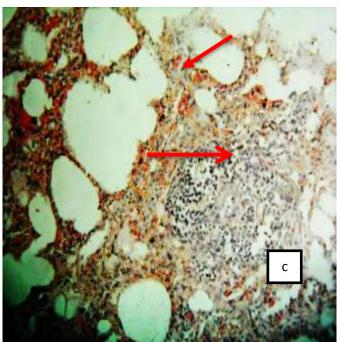

Figure 5. Lung of sheep infected with Hydatid cysts and Klebsiella *pneumonia* affected lungs showed A;B and C: interstitial Pneumonia with emphysema appearance as branching's from destructing parasitic effects and enclosed to heavy inflammatory cell infiltrations (red arrow).

Histopathological examined specimen 's lunges and livers shows acute phase of parasitic and bacterial infection appear as focal aggregation of neutrophil's and eosinophil's and fibrin us exudation and inflammation gradually converted to fibrous tissue at chronic phase of parasitic associated with bacterial infection, other Iraqi authors report's revealed similar pathogens (25). Klebsiella pneumonia caused severe infection and to highly mortality and food industrial losses, many researchers found that infectious Pneumonia in sheep can caused lower immune status which led to attacking of virulent parasitic infection as

granulose (33)Different Echinococcus pathogens with cystic lesions were detected by other authors in sheep of Iraq as well as associated with Klebsiella pneumonia (36,12) .Paleness anemia and blood losses as a results sharpness of protoscolices invasions intercellular space represents inflammatory response and tearing effects of parasites are agrees with (1). Loss of alveolar wall and dilation produced emphysematous changes were enclosed with reports of author.(32). K. pneumonia utilizes a variety of virulence factors, especially capsule polysaccharide, lipopolysaccharide, fimbriae, outer membrane

proteins and determinants for iron acquisition and nitrogen source utilization's, for survival immune evasion during infection (26). Examined lung's samples showed highly incidence of bacterial infection with K. pneumoniae in Iraqi cities and this agreed with some authors, who isolated the same bacteria from nose of infected sheep in Iraq. (2). Results showed presence of infection with two type of pathogen which is parasitic infection as well as bacterial infection and these results agreed with authors (2, 36.5). We found that examined samples of livers and lungs were infected and reported at significance's value (100%) occurrence for hydatid cysts as well as for Klebsiella pneumonia ,sudden death occurs mainly without sureness diagnosis of parasitic infection in most cases, as reporting in other's researches .(13,17, 20,36).

REFERENSCES

- 1. Akgul Ozmen C, and S. Onat. 2017. Computed tomography (CT) findings of pulmonary hydatid cysts in children and the factors related to cyst rupture. Med Sci. Monit 29: 3679-3686.
- 2. Abeer G. M., J. M. Nazar. and K. S. Amer. 2017. Identification of *Klebsiella pneumoniae* using API-20E analytical system and conventional PCR assay. International Journal of Current Microbiology and Applied Sciences ISSN: 2319-7706 (8):203-210.
- 3. Abdelrafee A, M. El-Shobari, W. Askar, AM. Sultan and A. El Nakeeb.2015 Longterm follow-up of 120 patients after hepaticojejunostomy for treatment of post-cholecystectomy bile duct injuries: a retrospective cohort study. Int. J. Surg.;18:205-10.
- 4. Barbaz DS and S.A. Izz al-Din .2019. ROLE of tenure in the feasibility of wheat production projects in Dhi-Qar. Governorate. Iraqi Journal of Agricultural Sciences:50(5):1218-1227
- 5. Bei Li, C. Zhenhong and L. Changting. 2014. Molecular pathogenesis of *klebsiella pneumoniae*. Article in future microbiology. Vol.9 no. 9 review
- 6-Beigh AB., M.M. Darzi, S. Bashir1, A. Shah and S.A. Shah. 2018. The pathology of cystic echinococcosis and structural details of hydatid cyst and protoscolex. Indian J. Vet. Pathol. 42(1):8-14

- 7. Beyhan YE and S. Umur.2011. Molecular characterization and prevalence of cystic echinococcosis in slaughtered water buffaloes in Turkey. Vet Parasitol. 2011;12(6):22-39.
- 8. Bum Jun J. 2018. *Klebsiella pneumonia* Liver Abscess. Infect Chemother. 2018 Sep; 50 (3):210-218
- 9. Cheng DL, YC. Liu, MY. Yen, CY. Liu, and RS. Wang .1991.Septic metastatic lesions of pyogenic liver abscess. Their association with Klebsiella pneumonia bacteremia in diabetic patients. Arch Intern Med.151: 1557-9.
- 10. Chung D.R, S.S. Lee, HR. Lee, H.B. Kim, H.J. Choi, JS. Eom, JS. Kim, YH. Choi, JS Lee, MH. Chung, YS. Kim, H. Lee, MS. Lee, and CK. Park .2007. Korean study group for liver abscess emerging invasive liver abscess caused by K1 serotype Klebsiella pneumonia in Korea. J Infect. 54:578-83
- 11. De la Rue M.L, K. Takano, J.F. Brochado C.V. Costa, A.G. Soares, K. Yamano, K. Yagi, Y. Katoh and K. Takahashi.2011. Infection of humans and animals with *Echinococcus granulosus* (G1 and G3 strains) and *E. ortleppi* in Southern Brazil. Vet Parasitol. 2011;177(1-2):97-103.
- 12. Dfiz B, A. Al-qurani, A. Al-Malki, E. Kheel and G. Esheba.2016. Pulmonary hydatid cyst in a 13 years old child: A Case Report . J Clin Case Rep 6: 1-3. 9
- 13. Fanne FA, M. Khamaisi and D. Mevorach. 2006. Spontaneous rupture of lung echinococcal cyst causing anaphylactic shock and respiratory distress syndrome. Thorax ;61(6):p. 550
- 14. Goto Y, K. Sato, K. Yahagi, O. Komatsu, H. Hoshina, C. Abiko, H. Yamasaki and M. Kawanaka .2010. Frequent isolation of *Echinococcus multilocularis* from the livers of racehorses slaughtered in Yamagata, Japan. Jpn J Infect Dis. 2010; 63(6):449-51
- 15. Hajialilo E, MF. Harandi, M. Sharbatkhori, H. Mirhendi and S. Rostami 2011. Genetic characterization of *Echinococcus granulosus* in camels, cattle and sheep from the south-east of Iran indicates the presence of the G3 genotype. J Helminthol. 2011 13:1-8
- 16. Hansen PS, and HC. Schønheyder. 1998. Pyogenic hepatic abscess.A10-year population-based retrospective study. APMIS.;106:396-402

- 17. Izzi, J. M. 2000. Maximization profits of productive institution or max. Sales. The Iraqi Journal of Agricultural Sciences. (31).4. 616-630
- 18. Liu Y.C, D.L. Cheng and C.L. Lin. 1986. Klebsiella pneumonia liver abscess associated with septic endophthalmitis. Arch Intern Med.146:1913-6.
- 19. Luna, L.G. 1968. Manual of Histologic staining Methods of the Armed ForcesInstitute of Pathology. 3rd ed. McGraw- Hill Book Co. New York.:134-140
- 20. Mashhadani A. M. and M. Abdul. 2006. Evaluation of financial for the peanut production in the governorate diyala production season 2003. The Iraqi Journal of Agric. Sci. (37). 2
- 21. Mavilia MG, M. Molina and GY Wu.2016. The evolving nature of hepatic abscess: a review. J Clin.Transl.Hepatol.; 4: 158-68
- 22. Pang TC, T.Fung, J. Samra, TJ. Hugh and RC. Smith 2011. Pyogenic liver abscess: an audit of 10 years' experience. World J Gastroenterol. 2011; 17:1622-30.
- 23. Pinto P .2017. Diagnóstico, tratamiento y seguimiento de la hidatidosis. Rev Chil Cir 69: 94-98
- 24. Peng YC,CL. Lin, FC. Sung.2018. Risk of pyogenic liver abscess and endoscopic sphincterotomy: a population-based cohort study. BMJ Open; 8:e018818.
- 25. Ryan KJ, Ray and CG eds. 2004. Sherris Medical Microbiology 4th ed. McGraw Hill. ISBN 0-8385-8529-9
- 26. Ronald E. Blanton, M. Timothy, E. Wachira, Eberhard, Zeyhle , M. Ernest Njoroge, K. Japheth, Magambo, and M. Peter Schantz. 1998. Oxfendazole Treatment for cystic hydatid disease in naturally infected animals. Antimicrobial agents and chemotherapy, Mar. 1998, p. 601–605 Vol. 42, No. 3 Copyright © 1998, American Society for Microbiology
- 27. Seadawy MAH. and M.JA. Al-Kaled 2012. Gross and histological comparison of hydatid cyst infection in livers of sheep and cows. AL-Qadisiya J Vet Med Sci 11:2-3

- 28. Siu L.K, K.M Yeh, J.C. Lin, P.C. Fung, and F.Y. Chang.2012.Klebsiella pneumonia liver abscess: a new invasive syndrome. Lancet Infect Dis.; 12:881-7
- 29. Sifri C.D. and L.C. Madoff.2015. Infections of the Liver and Biliary System (Liver Abscess, Cholangitis, Cholecystitis. In: Bennett JE, Dolin R, Blaser MJ, eds. Mandell, Douglas, and Bennett's Principles and Practice of Infectious Diseases. 8th ed. Philadelphia: Elsevier Saunders:960.
- 30. Spitalnik F. and M. D. Histology Director. 2017. Histology laboratory manual. College of Physicians and Surgeons Columbia University Patrice .pfs2101@Columbia.edu
- 31. Turton JF, H. Englender, SN. Gabriel, SE. Turton, ME. Kaufmann and TL. Pitt .2007. Genetically similar isolates of Klebsiella pneumonia serotype K1 causing liver abscesses in three continents. J Med Microbiol. 56:593-7
- 32. Ufuk Cobanoglu1 and Selvi Asker.2015. Complications of hydatid cysts in the lung. Journal of surgery and surgical research citation: cobanoglu. U, Asker S .J Surg Surgical Res 1(2): 023-028
- 33. Ünver E, M. Kaymak, Ö Caylan and M Kaptanoğlu.2017 Ruptured Pulmonary Cyst Echinococcosis Mimicking Tuberculosis in Childhood: A Case Report. TurkiyeParazitolDerg 41: 126-129
- 34. Varcasia A, S. Canu, A. Kogkos, AP. Pipia, A. Scala, Garippa G and A Seimenis.2007. Molecular characterization of Echinococcus granulosus in sheep and goats of Peloponnesus, Greece. Parasitol Res.101(4):1135-9
- 35. Wang J.H. YC. Liu, S.S. Lee, M.Y. Yen, Y.S. Chen, J.H. Wang, S.R. Wann and H.H. Lin1998. Primary liver abscess due to Klebsiella pneumoniae in Taiwan. Clin Infect Dis.;26:1434-8.
- 36. Zahraa S. Mahdi.2018. Pathological and Experimental Study of the Main Pulmonary Infection Isolated from Sheep in Holy Karbala Province. M.Sc. Thesis in Vet. Med. College .Baghdad University.